# Classification of First-Episode Schizophrenia Patients and Healthy Subjects by Automated MRI Measures of Regional Brain Volume and Cortical Thickness

Yoichiro Takayanagi<sup>1,2,6</sup>\*, Tsutomu Takahashi<sup>1</sup>, Lina Orikabe<sup>2,3</sup>, Yuriko Mozue<sup>4</sup>, Yasuhiro Kawasaki<sup>1</sup>, Kazue Nakamura<sup>1</sup>, Yoko Sato<sup>5</sup>, Masanari Itokawa<sup>2,6</sup>, Hidenori Yamasue<sup>3</sup>, Kiyoto Kasai<sup>3</sup>, Masayoshi Kurachi<sup>1</sup>, Yuji Okazaki<sup>2</sup>, Michio Suzuki<sup>1</sup>

Department of Neuropsychiatry, University of Toyama, Toyama, Japan, 2 Department of Psychiatry, Tokyo Metropolitan Matsuzawa Hospital, Tokyo, Japan,
Department of Neuropsychiatry, Graduate School of Medicine, University of Tokyo, Tokyo, Japan, 4 Tosa Hospital, Kochi, Japan, 5 Department of Radiology, Tokyo
Metropolitan Matsuzawa Hospital, Tokyo, Japan, 6 Tokyo Institute of Psychiatry, Tokyo, Japan

# Abstract

**Background:** Although structural magnetic resonance imaging (MRI) studies have repeatedly demonstrated regional brain structural abnormalities in patients with schizophrenia, relatively few MRI-based studies have attempted to distinguish between patients with first-episode schizophrenia and healthy controls.

*Method:* Three-dimensional MR images were acquired from 52 (29 males, 23 females) first-episode schizophrenia patients and 40 (22 males, 18 females) healthy subjects. Multiple brain measures (regional brain volume and cortical thickness) were calculated by a fully automated procedure and were used for group comparison and classification by linear discriminant function analysis.

*Results:* Schizophrenia patients showed gray matter volume reductions and cortical thinning in various brain regions predominantly in prefrontal and temporal cortices compared with controls. The classifiers obtained from 66 subjects of the first group successfully assigned 26 subjects of the second group with accuracy above 80%.

**Conclusion:** Our results showed that combinations of automated brain measures successfully differentiated first-episode schizophrenia patients from healthy controls. Such neuroimaging approaches may provide objective biological information adjunct to clinical diagnosis of early schizophrenia.

Citation: Takayanagi Y, Takahashi T, Orikabe L, Mozue Y, Kawasaki Y, et al. (2011) Classification of First-Episode Schizophrenia Patients and Healthy Subjects by Automated MRI Measures of Regional Brain Volume and Cortical Thickness. PLoS ONE 6(6): e21047. doi:10.1371/journal.pone.0021047

Editor: Ben J. Harrison, The University of Melbourne, Australia

Received February 2, 2011; Accepted May 17, 2011; Published June 21, 2011

**Copyright:** © 2011 Takayanagi et al. This is an open-access article distributed under the terms of the Creative Commons Attribution License, which permits unrestricted use, distribution, and reproduction in any medium, provided the original author and source are credited.

**Funding:** This study was supported by a Health and Labor Sciences Research Grant for Research on Psychiatric and Neurological Diseases and Mental Health (21-001) and a Research Grant for Nervous and Mental Disorders (21-3) from the Japanese Ministry of Health, Labour, and Welfare. The funders had no role in study design, data collection and analysis, decision to publish, or preparation of the manuscript.

Competing Interests: The authors have declared that no competing interests exist.

\* E-mail: y-takayanagi@sky.707.to

## Introduction

Schizophrenia is a disabling psychiatric disorder which usually begins to affect individuals during their adolescence or early adulthood and most patients continue to suffer social, economic, and psychological difficulties from the first manifestation of the illness. Currently, diagnoses of psychiatric disorders are made on the basis of clinical manifestations and associated psycho-social disturbances [1,2]. However, there is an evidence for diagnostic instability in psychotic patients at an early stage of illness [3,4]. Although an accurate diagnosis is considered a prerequisite for appropriate physical/psychological treatment for each patient, no objective biomarker has been identified.

Previous structural magnetic resonance imaging (MRI) studies have demonstrated gray matter reductions of fronto-temporolimbic brain regions in schizophrenia patients compared with those of healthy subjects [5–11]. Several MRI-based studies have attempted to distinguish schizophrenia patients from healthy subjects using a variety of approaches such as manually traced regions of interest (ROI) [12,13], voxel-based morphometry (VBM) [14–16], cortical pattern matching [17], and cortical thickness obtained by a surface-based approach [18]. These studies have generally reported high classification accuracies (ranging from 75% to 92%), suggesting the potential clinical (i.e., diagnostic) utility of structural MRI. The majority of such classification studies employed chronic schizophrenia patients [12,14–16,18]. To date, only two studies [13,17] have attempted to distinguish between first-episode patients and healthy subjects by structural MRI.

Recently, an automated surface-based approach which can reliably measure local mean cortical thickness has been developed [19]. Several MRI studies applying this technique to schizophrenia have yielded robust findings such as cortical thinning especially in prefrontal and temporal regions [20–25]. This surface-based approach also enables to perform cortical parcellation and

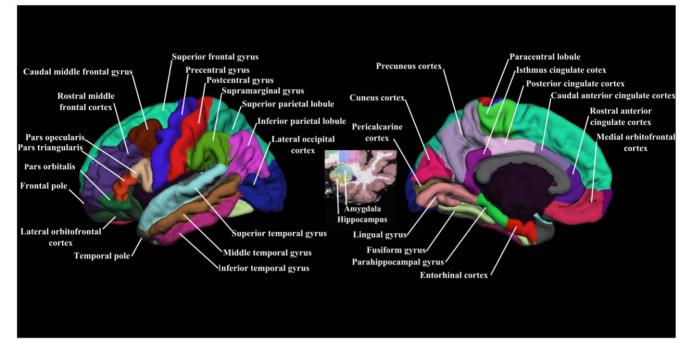

Figure 1. Representations of ROIs examined in this study on the left hemisphere. Cortical ROIs are shown in lateral view (left) and medial view (right). Two subcortical ROIs (i.e., amygdala and hippocampus) are visible in coronal view (middle). doi:10.1371/journal.pone.0021047.g001

A. First group	Control subjects		Schizophrenia patients n = 20		Analysis of variance	
	Mean	SD	Mean	SD	F	p
Age (years)	29.9	5.6	27.8	6.0	1.19	0.28
Handedness (number of right-handed)	16.0		19.0			
Socio-economic status	1.6	0.5	2.7	1.0	13.07	0.001
Parental socio-economic status	2.3	0.6	2.4	0.8	0.23	0.63
Estimated IQ	108.8	7.9	103.0	9.7	3.68	0.06
Duration of illness (months)			9.9	11.1		
Total BPRS score			40.2	11.5		
Antipsychotic medication (mg/day, chlorpromazine equiv.)			1074.5	487.9		
B. Second group	Control subjects		Schizophrenia patients		Analysis of variance	
	n=6		n=9		_	
	Mean	SD	Mean	SD	F	р
Age (years)	30.8	6.0	27.9	6.8	0.74	0.41
Handedness (number of right-handed)	6.0		7.0			
Socio-economic status	1.8	0.5	3.9	1.6	9.68	0.01
Description of the second state of the	2.3	0.4	2.3	0.7	0.37	0.56
Parental socio-economic status			106.2	10.6	1.38	0.26
	111.7	5.1	100.2	10.0	1150	
Estimated IQ	111.7	5.1	12.5	13.0		
Parental socio-economic status Estimated IQ Duration of illness (months) Total BPRS score	111.7	5.1				

Table 1. Demographic and clinical characteristics of the male subjects.

doi:10.1371/journal.pone.0021047.t001

measurement of regional cortical volumes [25–27]. These approaches have been validated by several studies [21,26,28,29]. By using these newly developed automated methods to assess brain morphology (i.e., cortical thickness and regional brain volumes). Desikan et al. [30] demonstrated successful classification of subjects with mild cognitive impairment, patients with Alzheimer's disease, and controls. To our knowledge, however, no studies have attempted to classify patients with schizophrenia and healthy subjects with this fully automated MRI-based analysis.

In this study, we intended to classify schizophrenia patients and healthy subjects using discriminant analysis with automated MRIbased measures of regional brain volume and cortical thickness. On the basis of findings of previous studies, we hypothesized that (1) cortical thinning and gray matter volume reductions in prefrontal and temporal regions would be seen in schizophrenia patients compared with controls, (2) and these MRI measures would differentiate schizophrenia patients from healthy subjects with good accuracy.

# **Materials and Methods**

#### Subjects

Fifty-two patients (29 males, 23 females) with first-episode schizophrenia were recruited from the inpatient population at Tokyo Metropolitan Matsuzawa Hospital. Inclusion criteria for first-episode schizophrenia patients were (1) first psychiatric hospitalization, (2) younger than 45 years old, (3) currently psychotic as reflected by the presence of at least one "positive" symptom, and (4) fulfilling the ICD-10 research criteria for schizophrenia. Two experienced psychiatrists separately examined

the patients within two weeks of admission and diagnostic consensus was confirmed. Furthermore, thorough medical record review was performed to confirm the diagnostic stability for all the patients during the follow-up periods (1 to 5 years) after first admission. All but three male patients with schizophrenia were right-handed. All patients had received antipsychotic medications at the time of scanning.

The control subjects consisted of 40 healthy volunteers (22 males, 18 females) who were recruited from the hospital staff and college students. All of the control subjects were right-handed. All control subjects were interviewed by psychiatrists using the questionnaire concerning their family and past histories, and present illness. Individuals who had a personal history of psychiatric illness or a family history of psychiatric disorders in their first degree relatives were excluded.

For the discriminant analysis described below, the subjects were randomly assigned to two independent groups. The first group consisted of 36 males (16 healthy subjects and 20 schizophrenia patients) and 30 females (13 healthy subjects and 17 schizophrenia patients). The second group for the prospective validation consisted of 15 males (6 healthy subjects and 9 schizophrenia patients) and 11 females (5 healthy subjects and 6 schizophrenia patients). Since the sample size of the present study is relatively modest, we assigned more subjects to the first group (i.e., about 70%) than to the second group to enhance the discriminating ability of the classifier.

In the schizophrenia patients, clinical symptoms were assessed using the Brief Psychiatric Rating Scale (BPRS) [31]. The premorbid IQ for schizophrenia patients and the present IQ for control subjects were estimated using the shortened version of the

A. First group	Control subjects		Schizophrenia patients		Analysis of variance	
	n = 13		n = 17			
	Mean	SD	Mean	SD	F	p
Age (years)	27.5	4.8	28.1	5.8	0.16	0.69
Handedness (number of right-handed)	14.0		17.0			
Socio-economic status	1.6	0.5	3.1	1.1	17.14	< 0.001
Parental socio-economic status	2.4	0.8	2.9	0.8	3.03	0.09
Estimated IQ	107.0	8.1	103.5	7.8	2.55	0.12
Duration of illness (months)			13.0	12.6		
Total BPRS score			37.4	9.7		
Antipsychotic medication (mg/day, chlorpromazine equiv.)			930.8	451.6		
B. Second group	Control subjects		Schizophrenia patients		Analysis of variance	
	n = 5		n=6			
	Mean	SD	Mean	SD	F	р
Age (years)	28.4	3.8	28.3	8.6	0.05	0.83
Handedness (number of right-handed)	4.0		6.0			
Socio-economic status	1.6	0.5	2.5	1.0	4.65	0.06
Parental socio-economic status	2.0	0.0	2.6	0.9	2.25	0.17
Estimated IQ	108.1	10.8	103.0	8.1	0.18	0.68
Duration of illness (months)			14.5	19.8		
Total BPRS score			36.5	4.4		

doi:10.1371/journal.pone.0021047.t002

Japanese version of the National Adult Reading Test (JART) [32]. The subjects' socio-economic status (SES) as well as parental SES was assessed using the Hollingshead's Index [33].

All subjects were physically healthy at the time of the study, and none had a lifetime history of serious head trauma, neurological illness, or serious medical or surgical illness. Individuals who met the ICD-10 research criteria for mental and behavioral disorders due to psychoactive substance use were excluded. All schizophrenia patients participated in this study after providing written informed consent. In addition, regal representatives of schizophrenia patients gave written informed consent. In case of unable to directly access to a patient's legal representative, oral informed consent was obtained using telephone, and this procedure was witnessed by at least two hospital staff and recorded in the medical chart. All control subjects also provided written informed consent. Since control group of this study consisted of only healthy adults, their legal representatives were not asked to give informed consents. This study was approved by the Committee on Medical Ethics of Tokyo Metropolitan Matsuzawa Hospital.

### MRI data acquisition

MR images were obtained using a Philips Intera 1.5-T scanner (Philips Medical Systems, Best, Netherlands) with a threedimensional sequence yielding 192 contiguous T1-weighted slices of 1.0-mm thickness in the axial plane. The imaging parameters were as follows: repetition time = 21 ms, echo time = 9.2 ms, flip angle =  $30^{\circ}$ , field of view = 256 mm, matrix size =  $256 \times 256$  pixels, voxel size =  $1.0 \times 1.0 \times 1.0$  mm<sup>3</sup>.

## Automated MRI data processing

Cortical reconstruction and volumetric segmentation were performed with the Freesurfer image analysis suite (version 4.5), which is documented and freely available for download online (http://surfer.nmr.mgh.harvard.edu/). This processing includes motion correction and averaging of multiple volumetric T1weighted images, removal of non-brain tissue using a hybrid watershed/surface deformation procedure [34], automated Talairach transformation, segmentation of the subcortical white matter and deep gray matter volumetric structures (including hippocampus and amygdala) [35,36], intensity normalization [37], tessellation of the gray matter/white matter boundary, automated topology correction [38,39], and surface deformation following intensity gradients to optimally place the gray/white and gray/cerebrospinal fluid (CSF) borders at the location where the greatest shift in intensity defines the transition to the other tissue class [19,40,41]. Once the cortical models are completed, a number of deformable procedures can be performed for further data processing and analysis.

Cortical thickness measurements were obtained by calculating the shortest distance from the gray/white boundary to the gray/ CSF boundary at each vertex on the tessellated surface [19]. The cerebral cortex of each MRI scan was automatically parcelled into regions of interest (ROIs) based on gyral and sulcal structure [26,42]. Both automated cortical thickness measurements and cortical parcellation have already been validated [21,26,28,29]. Figure 1 presents the neocortical ROIs and two limbic ROIs (hippocampus and amygdala) examined in this study. To control for head size in statistical analyses, the total intracranial volume (ICV) was calculated automatically [43].

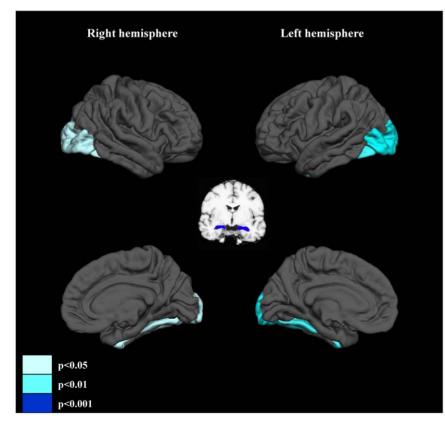

**Figure 2. ROIs for which the volumes were significantly reduced in schizophrenia patients compared with those of healthy subjects.** ROIs were differentially colored according to the p values of the post hoc tests. doi:10.1371/journal.pone.0021047.g002

## Statistical analysis-1 Group comparison

Demographic and clinical variables were compared by analysis of variance (ANOVA). The ROI volumes and the mean cortical thickness of ROIs were analyzed by repeated measures analysis of covariance (ANCOVA) with diagnosis and gender as betweensubject factors, hemisphere (left, right) as a within-subject factor, and age and ICV as covariates. To prevent possible type 1 error, we used false positive discovery rate (FDR) correction. For variables of which p-values remained significant even after the FDR correction, post hoc Scheffe's tests were used to follow up significant main effects or interactions.

# Statistical analysis-2 Classification by brain measures

The following statistical procedures were carried out separately for each gender, as was the case in our previous studies [12,13], on the basis of the gender differences in brain morphology found in this study (described below) as well as the evidence for gender differences in brain morphology among healthy subjects [44] and gender-specific brain structural changes in schizophrenia patients [45,46].

**Transformation of brain measures into z scores.** The volumes and mean cortical thickness of ROIs were expressed as standardized z scores corrected by regression analysis for the variations in head size and age of the control subjects, as described in our previous studies [12,13]. Briefly, the ROI volume and mean cortical thickness for the control group were regressed against ICV and age, yielding a residual value for each control subject. The ROI volume and mean cortical thickness for the same equation as for the control group to calculate the residual value for each patient. The mean residual

values and standard deviation (SD) derived from the control subjects were used to calculate z scores (z = [residual value - mean residual value for control subjects]/SD). For the control subjects, the expected mean z score was 0 with an SD of 1. The use of standardized z scores allows analysis of disease-related changes independent of head size and normal aging.

Linear discriminant function analysis. For the first group, discriminant function analysis was conducted using z scores as independent variables to assess the possibility of classifying diagnostic groups by a combination of brain measures. The variables were entered in a stepwise manner. Since we employed a stepwise variable selection, the number of variables which were entered into the discriminant analysis varied depending on the inclusion and exclusion criteria. In this study, relatively conservative inclusion criteria were used for the stepwise selection, which were set at p<0.05 to enter and p>0.1 to remove. If we used a more liberal criterion, more variables could be used for the discriminant function, vice versa. For each step, always a measure whose p-value is the smallest and smaller than 0.05 is entered to the discriminant function. Similar to a stepwise linear regression analysis, however, p-values of variables vary for each step. If a p-value of a measure that has already been entered to the model exceeds 0.1, this variable is removed at this step. If a p-value of the measure is 0.06 (i.e., <0.1), it remains in the model. However, if a measure with a p-value of 0.06 has yet to be entered in the model, it is still out of the model at this step. For each subject of the second group, the discriminant score was calculated using the discriminant function derived from the first group and his/her diagnosis was predicted based on the discriminant score. Since the p-value for the stepwise variable selection was computed

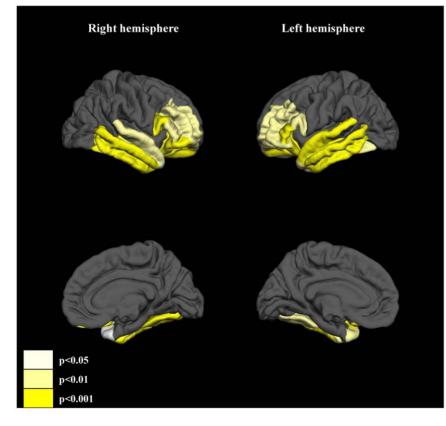

Figure 3. Significant cortical thinning of ROIs in schizophrenia patients compared with that of healthy subjects observed in this study. ROIs were differentially colored according to the p values of the post hoc tests. doi:10.1371/journal.pone.0021047.g003

solely from the first group, the classification of the second group was achieved independently of subjects' diagnosis of the second group. Sensitivity, specificity, accuracy, positive predictive value (PPV), negative predictive value (NPV), and false positive rate (FPR) of the classifier were calculated. Detailed descriptions of discriminant function analysis and stepwise variable selection can be found at the Statsoft website (http://www.statsoft.com/textbook/).

All statistical analyses were performed using the STATISTICA 06J software package (Statsoft, Tulsa, OK).

### Results

### Demographic and clinical characteristics

Tables 1 and 2 present the results of group comparison of the demographic and clinical measures of male subjects and female subjects, respectively. When all subjects were combined, there were significant main effects of diagnosis on SES (F=41.77, df=1,87, p<0.001) and estimated IQ (F=6.90, df=1,85, p=0.01). Post hoc tests showed that schizophrenia patients had lower SES (p<0.001) and lower estimated IQ (p=0.01) than controls.

### Comparison of the brain measures

Tables S1 and S2 show the comparisons of the volumes and the mean cortical thicknesses of ROIs among diagnostic groups, respectively. Below, we describe the significant results of post hoc tests.

**Comparison of the ROI volumes.** Post hoc tests demonstrated significant gray matter volume reductions of the

bilateral hippocampus (p<0.001 for both hemispheres), the bilateral fusiform gyri (p=0.002 for left, p=0.024 for right), and the bilateral lateral occipital cortices (p=0.001 for left, p=0.014 for right) in schizophrenia patients compared with those of healthy subjects (Figure 2). Gender differences of ROI volumes were seen in the bilateral amygdala (male>female, p<0.001 for both hemispheres).

**Comparison of the mean thickness of ROIs.** Significant cortical thinning in schizophrenia patients compared with controls was observed in the bilateral rostral middle frontal gyri (p = 0.007 for left, p = 0.007 for right), the bilateral pars opecularis (p = 0.002 for left, p < 0.001 for right), the bilateral pars orbitalis (p < 0.001 for left, p < 0.001 for right), the bilateral pars orbitalis (p = 0.002 for left, p < 0.001 for right), the bilateral pars orbitalis (p = 0.002 for left, p < 0.001 for right), the bilateral pars orbitalis (p = 0.002 for left, p < 0.001 for right), the bilateral pars orbitalis (p = 0.002 for left, p < 0.001 for right), the bilateral lateral orbitofrontal cortices (p < 0.001 for left, p = 0.001 for right), the bilateral superior temporal gyri (p < 0.001 for left, p = 0.001 for right), the bilateral inferior temporal gyri (p < 0.001 for both hemispheres), the bilateral inferior temporal gyri (p < 0.001 for both hemispheres), the bilateral fusiform gyri (p = 0.005 for left, p < 0.001 for right), and the bilateral temporal pole (p = 0.004 for left, p = 0.04 for right) (Figure 3).

# Classification of schizophrenia patients and healthy subjects by brain measures

Among male subjects, the following 2 measures were entered in a stepwise manner: the left lateral occipital cortex volume and right lateral orbitofrontal cortex thickness (Figure 4). Accuracy, sensitivity, specificity, PPV, NPV and FPV of the obtained classifier were 86.1%, 80.0%, 93.8%, 94.1%, 78.9%, and 5.9%, respectively in the first male cohort. In the second cohort, the

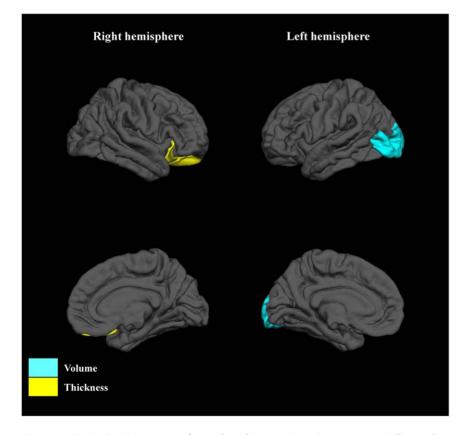

**Figure 4. Discriminative pattern for male subjects.** Selected regions were differentially colored when volume (blue) or thickness (yellow) of those regions were entered into the model. doi:10.1371/journal.pone.0021047.g004

classifier correctly assigned 86.7% of the subjects. Accuracy, sensitivity, specificity, PPV, NPV and FPV for second cohort were 86.7%, 88.9%, 83.3%, 88.9%, 83.3%, and 11.1%, respectively (Table 3).

During the stepwise procedure, the following 5 measures were selected as variables in female subjects: the left temporal pole volume, the right medial orbitofrontal cortex volume, the right pars triangularis volume, the left pars orbitalis thickness, and the left superior temporal gyrus thickness (Figure 5). Accuracy, sensitivity, specificity, PPV, NPV and FPV of the classifier were 96.7%, 94.1%, 100%, 100%, 92.9%, and 0%, respectively in the first female cohort. Obtained classifier correctly classified 81.2% of the subjects of the second cohort. Accuracy, sensitivity, specificity, PPV, NPV and FPV, sensitivity, specificity, PPV, NPV and FPV for the second cohort were 81.2%, 66.7%, 100%, 100%, 71.4%, and 0%, respectively (Table 3).

### Discussion

#### Classification performance

Table 3. Classification performance.

To the best of our knowledge, this is the first MRI study to reliably classify first-episode patients with schizophrenia and healthy subjects using fully automated MRI-based discriminant analysis based on both brain regional volumes and regional cortical thicknesses. Our results were comparable to those of previous MRI-based classification studies in chronic [14–16,18] and first-episode [13,17] schizophrenia patients. Our results

A. First group	Male (r	n = 36)	Female	Female (n = 30)		
	Predict	ed diagnosis	Predict	Predicted diagnosis		
	нс	SZ	нс	sz		
Clinical diagnosis						
HC	15	1	13	0		
SZ	4	16	1	16		
Accuracy (%)	86.1		96.7			
Sensitivity (%)	80.0		94.1			
Specificity (%)	93.8		100.0			
PPV (%)	94.1		100.0			
NPV (%)	78.9		92.9			
FPR (%)	5.9		0.0			
		Male (n = 15)		Female (n = 11)		
B. Second group	Male (r	า = 15)	Female	(n = 11)		
B. Second group		n = 15) ed diagnosis		ed diagnosis		
B. Second group						
B. Second group	Predict	ed diagnosis	Predict	ed diagnosis		
	Predict	ed diagnosis	Predict	ed diagnosis		
Clinical diagnosis	Predict HC	sz	Predict HC	ed diagnosis SZ		
Clinical diagnosis HC	Predict HC	sed diagnosis SZ	Predict HC	ed diagnosis SZ		
Clinical diagnosis HC SZ	Predict HC 5 1	sed diagnosis SZ	Predict HC 5 2	ed diagnosis SZ		
Clinical diagnosis HC SZ Accuracy (%)	<b>Predict</b> <b>HC</b> 5 1 86.7	sed diagnosis SZ	Predict HC 5 2 81.2	ed diagnosis SZ		
Clinical diagnosis HC SZ Accuracy (%) Sensitivity (%)	<b>Predict</b> <b>HC</b> 5 1 86.7 88.9	sed diagnosis SZ	Predict HC 5 2 81.2 66.7	ed diagnosis SZ		
Clinical diagnosis HC SZ Accuracy (%) Sensitivity (%) Specificity (%)	Predict HC 5 1 86.7 88.9 83.3	sed diagnosis SZ	Predict HC 5 2 81.2 66.7 100.0	ed diagnosis SZ		

FPR, false positive rate; HC, healthy control; NPV, negative predictive value; PPV, Positive predictive value; SZ, schizophrenia.

doi:10.1371/journal.pone.0021047.t003

suggest that the combination of automated brain measures is a candidate for an objective biological marker of early schizophrenia adjunct to clinical diagnosis.

In the present study, the fronto-temporolimbic regions as well as the occipital cortex exhibited the discriminative patterns among the diagnostic groups. These patterns appear to be somewhat different from those of previous classification studies between schizophrenia patients and healthy controls using whole brain analysis by VBM [16] or cortical pattern matching [17], which highlighted the fronto-temporal regions as contributing to between-group differentiation. Interestingly, we replicated recent findings by Rimol et al. [47] in showing robust cortical thinning of posterior cortices in first-episode schizophrenia. Our results might thus suggest that combination of cortical thickness (including occipital regions) and gray matter volume contributed to high classification accuracies reported in this study.

Several studies have attempted to distinguish between persons with psychiatric conditions and healthy controls using neuropsychological tests [48], a combination of structural brain measures and neuropsychological tests [49], and functional MRI [50]. Although these previous studies also reported high classification accuracy, neuropsychological and functional measures are considered more susceptible to the subjects' condition (i.e., statedependent). In contrast, brain morphologic changes in schizophrenia are considered to be more static and already exist at the first episode of the illness [5] or even before/during the onset of overt psychosis [51-53] Our findings that MRI measures alone could reliably differentiate healthy controls and schizophrenia patients might thus suggest a role of brain structural measures in the earlier detection of psychosis. In fact, a recent VBM-based classification study demonstrated successful discrimination of individuals with at risk mental state (ARMS) who later developed psychosis from those without transition to psychosis [54].

# Volume reductions and cortical thinning of ROIs in patients

This study demonstrated significant gray matter volume reductions of temporal, limbic, and occipital regions in schizophrenia patients compared with those of controls. In schizophrenia patients, significant cortical thinning was more widely observed, relative to volume reductions, in prefrontal and temporal regions. These results are consistent with previous studies that reported fronto-temporolimbic gray matter volume reductions [5-11] and cortical thinning of prefrontal/temporal regions [20-25] in schizophrenia patients. Prefrontal and temporolimbic regions are considered to be involved in cognitive function, auditory/visual processing, speech, emotional processing, executive function, and decision-making, all of which are often impaired in schizophrenia patients [55-57]. Onitsuka et al. [58] demonstrated volume reductions of the bilateral occipital sub-region (the visual association areas), which largely includes the lateral occipital cortex where the schizophrenia patients had a decreased volume in this study. In general, the present study has replicated the brain structural abnormalities in schizophrenia patients demonstrated in previous MRI-based studies.

Gender difference was seen in the bilateral amygdala volume (male>female) in accordance with previous studies [44]. In order to exclude such gender effect which potentially confounds classification analyses, we divided the subjects into male and female cohorts in this study.

## Limitations

A few limitations in this study should be taken into account. First, this study was partly limited by the lack of inclusion of other

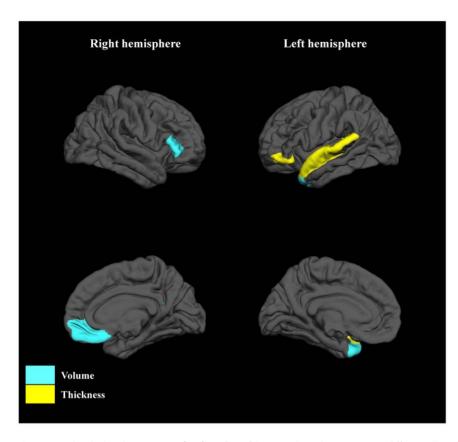

Figure 5. Discriminative pattern for female subjects. Selected regions were differentially colored when volume (blue) or thickness (yellow) of those regions were entered into the model. doi:10.1371/journal.pone.0021047.q005

psychiatric disorders such as bipolar affective disorder (BD). Our preliminary classification analysis using the current sample as well as 15 BD patients [8 males (mean age, 33.5 years) and 7 females (mean age, 33.7 years)] correctly assigned 81.4% of male subjects and 87.5% of female subjects, respectively (unpublished data). However, larger number of BD patients will be needed to delineate the conclusion that such technique may possibly attribute to the clinical diagnosis of different psychiatric conditions. Second, the higher socio-economic status of control group compared to schizophrenia patients might have confounded the analyses, although parental socio-economic status was not different between groups. Third, the results may have been influenced by antipsychotic medication that all patients in this study had received prior to scanning [59-61]. Finally, as the sample size of this study is modest (51 males and 41 females), we needed to assign more subjects to the training cohort than to the validation cohort in order to obtain more reliable classifiers. A larger number of subjects should be tested for validation in future study.

# Conclusion

In conclusion, our results showed that combinations of fully automated brain measures successfully classified diagnostic groups (i.e., schizophrenia patients and controls), and suggest that such neuroimaging approaches may provide objective biological information adjunct to clinical diagnosis of early schizophrenia.

## References

 American Psychiatric Association (1994) Diagnostic and statistical manual of mental disorders, 4th ed. (DSM-IV). Washington DC: APA.

## **Supporting Information**

**Table S1** The results of comparison of the ROI volumes between schizophrenia patients and healthy controls. (XLSX)

**Table S2**The results of comparison of the mean thickness of theROIs between schizophrenia patients and healthy controls.(XLSX)

### Acknowledgments

The authors are grateful to the technical supports of the Grant-in-Aid for Scientific Research on Innovative Areas (Comprehensive Brain Science Network) from the Ministry of Education, Science, Sports and Culture of Japan. We also thank Dr. Kiyotaka Nemoto (Tsukuba University) for suggestion on MRI data analyses.

## **Author Contributions**

Conceived and designed the experiments: YT MS MK. Performed the experiments: YT LO YM YS. Analyzed the data: YT MS TT YK KN. Wrote the paper: YT MS TT HY KK. Supervised the overall research project: MI YO.

 World Health Organization (1993) The ICD-10 classification of mental and behavioral disorders: Diagnostic criteria for research. Geneva, Switzerland.

- Haahr U, Friis S, Larsen TK, Melle I, Johannessen JO, et al. (2008) First-episode psychosis: Diagnostic stability over one and two years. Psychopathology 41(5): 322–329.
- Salvatore P, Baldessarini RJ, Tohen M, Khalsa HM, Sanchez-Toledo JP, et al. (2009) McLean-harvard international first-episode project: Two-year stability of DSM-IV diagnoses in 500 first-episode psychotic disorder patients. J Clin Psychiatry 70(4): 458–466.
- Elison-Wright I, Glahn DC, Laird AR, Thelen SM, Bullmore E (2008) The anatomy of first-episode and chronic schizophrenia: An anatomical likelihood estimation meta-analysis. Am J Psychiatry 165(8): 1015–1023.
- Fornito A, Yucel M, Patti J, Wood SJ, Pantelis C (2009) Mapping grey matter reductions in schizophrenia: An anatomical likelihood estimation analysis of voxel-based morphometry studies. Schizophr Res 108(1–3): 104–113.
- Glahn DC, Laird AR, Ellison-Wright I, Thelen SM, Robinson JL, et al. (2008) Meta-analysis of gray matter anomalies in schizophrenia: Application of anatomic likelihood estimation and network analysis. Biol Psychiatry 64(9): 774–781.
- Honea R, Crow TJ, Passingham D, Mackay CE (2005) Regional deficits in brain volume in schizophrenia: A meta-analysis of voxel-based morphometry studies. Am J Psychiatry 162(12): 2233–2245.
- McCarley RW, Wible CG, Frumin M, Hirayasu Y, Levitt JJ, et al. (1999) MRI anatomy of schizophrenia. Biol Psychiatry 45(9): 1099–1119.
- Shenton ME, Dickey CC, Frumin M, McCarley RW (2001) A review of MRI findings in schizophrenia. Schizophr Res 49(1–2): 1–52.
- Wright IC, Rabe-Hesketh S, Woodruff PW, David AS, Murray RM, et al. (2000) Meta-analysis of regional brain volumes in schizophrenia. Am J Psychiatry 157(1): 16–25.
- Nakamura K, Kawasaki Y, Suzuki M, Hagino H, Kurokawa K, et al. (2004) Multiple structural brain measures obtained by three-dimensional magnetic resonance imaging to distinguish between schizophrenia patients and normal subjects. Schizophr Bull 30(2): 393–404.
- Takayanagi Y, Kawasaki Y, Nakamura K, Takahashi T, Orikabe L, et al. (2010) Differentiation of first-episode schizophrenia patients from healthy controls using ROI-based multiple structural brain variables. Prog Neuropsychopharmacol Biol Psychiatry 34(1): 10–17.
- Davatzikos C, Shen D, Gur RC, Wu X, Liu D, et al. (2005) Whole-brain morphometric study of schizophrenia revealing a spatially complex set of focal abnormalities. Arch Gen Psychiatry 62(11): 1218–1227.
- Fan Y, Shen D, Gur RC, Gur RE, Davatzikos C (2007) COMPARE: Classification of morphological patterns using adaptive regional elements. IEEE Trans Med Imaging 26(1): 93–105.
- Kawasaki Y, Suzuki M, Kherif F, Takahashi T, Zhou SY, et al. (2007) Multivariate voxel-based morphometry successfully differentiates schizophrenia patients from healthy controls. Neuroimage 34(1): 235–242.
- Sun D, van Erp TG, Thompson PM, Bearden CE, Daley M, et al. (2009) Elucidating a magnetic resonance imaging-based neuroanatomic biomarker for psychosis: Classification analysis using probabilistic brain atlas and machine learning algorithms. Biol Psychiatry 66(11): 1055–1060.
- Yoon U, Lee JM, Im K, Shin YW, Cho BH, et al. (2007) Pattern classification using principal components of cortical thickness and its discriminative pattern in schizophrenia. Neuroimage 34(4): 1405–1415.
- Fischl B, Dale AM (2000) Measuring the thickness of the human cerebral cortex from magnetic resonance images. Proc Natl Acad Sci U S A 97(20): 11050–11055.
- Goldman AL, Pezawas L, Mattay VS, Fischl B, Verchinski BA, et al. (2009) Widespread reductions of cortical thickness in schizophrenia and spectrum disorders and evidence of heritability. Arch Gen Psychiatry 66(5): 467–477.
- Kuperberg GR, Broome MR, McGuire PK, David AS, Eddy M, et al. (2003) Regionally localized thinning of the cerebral cortex in schizophrenia. Arch Gen Psychiatry 60(9): 878–888.
- Narr KL, Bilder RM, Toga AW, Woods RP, Rex DE, et al. (2005) Mapping cortical thickness and gray matter concentration in first episode schizophrenia. Cereb Cortex 15(6): 708–719.
- Nesvag R, Lawyer G, Varnas K, Fjell AM, Walhovd KB, et al. (2008) Regional thinning of the cerebral cortex in schizophrenia: Effects of diagnosis, age and antipsychotic medication. Schizophr Res 98(1–3): 16–28.
- Schultz CC, Koch K, Wagner G, Roebel M, Schachtzabel C, et al. (2010) Reduced cortical thickness in first episode schizophrenia. Schizophr Res 116(2– 3): 204–209.
- Venkatasubramanian G, Jayakumar PN, Gangadhar BN, Keshavan MS (2008) Automated MRI parcellation study of regional volume and thickness of prefrontal cortex (PFC) in antipsychotic-naive schizophrenia. Acta Psychiatr Scand 117(6): 420–431.
- Desikan RS, Segonne F, Fischl B, Quinn BT, Dickerson BC, et al. (2006) An automated labeling system for subdividing the human cerebral cortex on MRI scans into gyral based regions of interest. Neuroimage 31(3): 968–980.
- Kim JJ, Kim DJ, Kim TG, Seok JH, Chun JW, et al. (2007) Volumetric abnormalities in connectivity-based subregions of the thalamus in patients with chronic schizophrenia. Schizophr Res 97(1–3): 226–235.
- Rosas HD, Liu AK, Hersch S, Glessner M, Ferrante RJ, et al. (2002) Regional and progressive thinning of the cortical ribbon in huntington's disease. Neurology 58(5): 695–701.
- Salat DH, Buckner RL, Snyder AZ, Greve DN, Desikan RS, et al. (2004) Thinning of the cerebral cortex in aging. Cereb Cortex 14(7): 721–730.

- Desikan RS, Cabral HJ, Hess CP, Dillon WP, Glastonbury CM, et al. (2009) Automated MRI measures identify individuals with mild cognitive impairment and alzheimer's disease. Brain 132(Pt 8): 2048–2057.
- Overall JE, Gorham DR (1962) The brief psychiatric rating scale. Psychol Rep 10: 799–812.
- Uetsuki M, Matsuoka K, Kasai K, Araki T, Suga M, et al. (2007) Estimation of premorbid IQ by shortened version of JARTs in schizophrenia. Seishin Igaku 49: 17–23.
- Hollingshead AB (1975) Four factor index of social position. New Heaven, CT: Yale Press.
- 34. Segonne F, Dale AM, Busa E, Glessner M, Salat D, et al. (2004) A hybrid approach to the skull stripping problem in MRI. Neuroimage 22(3): 1060–1075.
- Fischl B, Salat DH, Busa E, Albert M, Dieterich M, et al. (2002) Whole brain segmentation: Automated labeling of neuroanatomical structures in the human brain. Neuron 33(3): 341–355.
- Fischl B, Salat DH, van der Kouwe AJ, Makris N, Segonne F, et al. (2004) Sequence-independent segmentation of magnetic resonance images. Neuroimage 23 Suppl 1: S69–84.
- Sled JG, Zijdenbos AP, Evans AC (1998) A nonparametric method for automatic correction of intensity nonuniformity in MRI data. IEEE Trans Med Imaging 17(1): 87–97.
- Fischl B, Liu A, Dale AM (2001) Automated manifold surgery: Constructing geometrically accurate and topologically correct models of the human cerebral cortex. IEEE Trans Med Imaging 20(1): 70–80.
- Segonne F, Pacheco J, Fischl B (2007) Geometrically accurate topologycorrection of cortical surfaces using nonseparating loops. IEEE Trans Med Imaging 26(4): 518–529.
- Dale AM, Fischl B, Sereno MI (1999) Cortical surface-based analysis. I. segmentation and surface reconstruction. Neuroimage 9(2): 179–194.
- Dale AM, Sereno MI (1993) Improved localization of cortical activity by combining EEG and MEG with MRI cortical surface reconstruction: A linear approach. J Cogn Neurosci 5: 162–176.
- Fischl B, van der Kouwe A, Destrieux C, Halgren E, Segonne F, et al. (2004) Automatically parcellating the human cerebral cortex. Cereb Cortex 14(1): 11–22.
- 43. Buckner RL, Head D, Parker J, Fotenos AF, Marcus D, et al. (2004) A unified approach for morphometric and functional data analysis in young, old, and demented adults using automated atlas-based head size normalization: Reliability and validation against manual measurement of total intracranial volume. Neuroimage 23(2): 724–738.
- Cosgrove KP, Mazure CM, Staley JK (2007) Evolving knowledge of sex differences in brain structure, function, and chemistry. Biol Psychiatry 62(8): 847–855.
- Goldstein JM, Seidman IJ, O'Brien LM, Horton NJ, Kennedy DN, et al. (2002) Impact of normal sexual dimorphisms on sex differences in structural brain abnormalities in schizophrenia assessed by magnetic resonance imaging. Arch Gen Psychiatry 59(2): 154–164.
- 46. Takahashi T, Kawasaki Y, Kurokawa K, Hagino H, Nohara S, et al. (2002) Lack of normal structural asymmetry of the anterior cingulate gyrus in female patients with schizophrenia: A volumetric magnetic resonance imaging study. Schizophr Res 55(1–2): 69–81.
- Rimol LM, Hartberg CB, Nesvag R, Fennema-Notestine C, Hagler DJ, Jr., et al. (2010) Cortical thickness and subcortical volumes in schizophrenia and bipolar disorder. Biol Psychiatry 68(1): 41–50.
- Fleck DE, Sax KW, Strakowski SM (2001) Reaction time measures of sustained attention differentiate bipolar disorder from schizophrenia. Schizophr Res 52(3): 251–259.
- Pardo PJ, Georgopoulos AP, Kenny JT, Stuve TA, Findling RL, et al. (2006) Classification of adolescent psychotic disorders using linear discriminant analysis. Schizophr Res 87(1–3): 297–306.
- Calhoun VD, Maciejewski PK, Pearlson GD, Kiehl KA (2008) Temporal lobe and "default" hemodynamic brain modes discriminate between schizophrenia and bipolar disorder. Hum Brain Mapp 29(11): 1265–1275.
- Borgwardt SJ, McGuire PK, Aston J, Gschwandtner U, Pfluger MO, et al. (2008) Reductions in frontal, temporal and parietal volume associated with the onset of psychosis. Schizophr Res 106(2–3): 108–114.
- Pantelis C, Velakoulis D, McGorry PD, Wood SJ, Suckling J, et al. (2003) Neuroanatomical abnormalities before and after onset of psychosis: A crosssectional and longitudinal MRI comparison. Lancet 361(9354): 281–288.
- Takahashi T, Wood SJ, Yung AR, Soulsby B, McGorry PD, et al. (2009) Progressive gray matter reduction of the superior temporal gyrus during transition to psychosis. Arch Gen Psychiatry 66(4): 366–376.
- Koutsouleris N, Meisenzahl EM, Davatzikos C, Bottlender R, Frodl T, et al. (2009) Use of neuroanatomical pattern classification to identify subjects in at-risk mental states of psychosis and predict disease transition. Arch Gen Psychiatry 66(7): 700–712.
- Antonova E, Sharma T, Morris R, Kumari V (2004) The relationship between brain structure and neurocognition in schizophrenia: A selective review. Schizophr Res 70(2–3): 117–145.
- Binder JR, Frost JA, Hammeke TA, Bellgowan PS, Springer JA, et al. (2000) Human temporal lobe activation by speech and nonspeech sounds. Cereb Cortex 10(5): 512–528.
- Krawczyk DC (2002) Contributions of the prefrontal cortex to the neural basis of human decision making. Neurosci Biobehav Rev 26(6): 631–664.

- Onitsuka T, McCarley RW, Kuroki N, Dickey CC, Kubicki M, et al. (2007) Occipital lobe gray matter volume in male patients with chronic schizophrenia: A quantitative MRI study. Schizophr Res 92(1–3): 197–206.
- Lieberman JA, Tollefson GD, Charles C, Zipursky R, Sharma T, et al. (2005) Antipsychotic drug effects on brain morphology in first-episode psychosis. Arch Gen Psychiatry 62(4): 361–370.
- Molina V, Reig S, Sanz J, Palomo T, Benito C, et al. (2005) Increase in gray matter and decrease in white matter volumes in the cortex during treatment with atypical neuroleptics in schizophrenia. Schizophr Res 80(1): 61–71.
- van Haren NE, Hulshoff Pol HE, Schnack HG, Cahn W, Mandl RC, et al. (2007) Focal gray matter changes in schizophrenia across the course of the illness: A 5-year follow-up study. Neuropsychopharmacology 32(10): 2057–2066.